© Cambridge University Press, 2017. This is an Open Access article, distributed under the terms of the Creative Commons Attribution licence (http://creativecommons.org/licenses/by/4.0/), which permits unrestricted re-use, distribution, and reproduction in any medium, provided the original work is properly cited. doi:10.1017/erm.2017.8

## Bilateral Wilms tumour: a review of clinical and molecular features

JOCELYN CHARLTON<sup>1</sup>†, SABINE IRTAN<sup>1,2</sup>†, CHRISTOPHE BERGERON<sup>3</sup>, KATHY PRITCHARD-JONES<sup>1</sup>\*

<sup>1</sup>UCL Institute of Child Health, University College London, London, UK, <sup>2</sup>Paediatric Surgery Department, Trousseau Hospital, Paris, France, and <sup>3</sup>Centre Léon Bérard, Institut d'Hématologie et d'Oncologie Pédiatrie, Lyon, France

Wilms tumour (WT) is the most common paediatric kidney cancer and affects approximately one in 10 000 children. The tumour is associated with undifferentiated embryonic lesions called nephrogenic rests (NRs) or, when diffuse, nephroblastomatosis. WT or NRs can occur in both kidneys, termed bilateral disease, found in only 5-8% of cases. Management of bilateral WT presents a major clinical challenge in terms of maximising survival, preserving renal function and understanding underlying genetic risk. In this review, we compile clinical data from 545 published cases of bilateral WT and discuss recent progress in understanding the molecular basis of bilateral WT and its associated precursor NRs in the context of the latest radiological, surgical and epidemiological features.

#### Introduction

Wilms tumour (WT) is a rare kidney cancer that occurs almost exclusively in childhood, with a prevalence of one in 10 000 children younger than 15 years of age. This embryonal tumour generally shows mimicry of cell types seen during normal nephrogenesis, with the classical 'triphasic' WT comprising undifferentiated blastemal cells with differentiation towards both stromal and epithelial elements. The genetics of the embryonal tumours of childhood underpinned Knudson's two-hit hypothesis for cancer generation whereby a tumour suppressor gene is silenced by either germline or random somatic loss-of-function mutation of one allele, with the remaining allele lost as a second event post-natally. Hereditary cases are predicted to occur earlier and be more likely to present bilaterally in paired organs such as the kidney. However, when the first WT gene (WT1) was identified, it was found to account for only a minority of bilateral and familial WT cases. Indeed, genetic predisposition to WT is uncommon ( $\sim$ 5% of all cases) and can be owing to one of several different genetic or epigenetic changes (Ref. 1, 2). With the recent discovery of many new WT genes, the proportion with known genetic predisposition may increase, especially if some have low penetrance (Refs 3, 4, 5).

WTs presenting as bilateral disease can be associated with early disruption in renal development, not only because of involvement of both kidneys but due to the fact that in nearly all cases, tumours are associated with the presence of precursor lesions termed nephrogenic rests (NRs). NRs are clusters of residual

†These authors contributed equally to this work.

embryonic renal cells persisting in a mature kidney that result from incomplete differentiation of metanephric blastema into mature renal parenchyma (Refs 6, 7). Two types of NR are recognised based on morphological features and anatomical location within the kidney. Intralobar NR (ILNR) are usually observed singularly and show predominant stromal composition and often mature fat cells with irregular, indistinct borders and are located towards the renal medulla whereas perilobar NR (PLNR) are often numerous and diffuse located towards the periphery of the renal lobule composed predominantly of blastemal cells with well-defined borders that develop epithelial structures and sclerosis with age (Refs 6, 7). Nephroblastomatosis is defined as the presence of multiple or diffuse NR. In unilateral WTs, NRs are usually only detectable by histology whereas in bilateral WT, the proliferating NRs may be large enough to be seen on imaging (Ref. 8). The term 'bilateral disease' is used to encompass bilateral WT, WT in one kidney with nephroblastomatosis in the other, or bilateral nephroblastomatosis, as these cannot always be easily distinguished on imaging. Whilst NRs are considered benign and can regress spontaneously or under chemotherapy, they have a significant risk of progression to WT (Ref. 9).

Bilateral disease can be synchronous (both kidneys affected at the same time) or metachronous (one affected after the other), which occurs in 6.3 and 0.85% WT patients respectively (Ref. 10) with an overall frequency of  $\sim 5$  to 8% (Refs 11, 12). In general, PLNRs are associated with synchronous

bilateral WT, whereas ILNRs are more strongly associated with metachronous WT (Ref. 6). As expected from Knudson's two-hit model, the median age of onset of bilateral WT is younger than for unilateral WT – under 2 years compared with 38 months. What remains unexplained is the remarkable female excess seen in bilateral WT (Ref. 12). Furthermore, the bimodal distribution of age at onset implies a genetic complexity that is as yet only partially understood. For both unilateral and bilateral WT, age at diagnosis is affected by the presence of NRs, patient sex (males are diagnosed on average 6 months earlier than females), underlying syndromes and laterality (Refs 6, 10).

At present, bilateral disease is treated with preoperative chemotherapy at time of diagnosis followed by surgery. A major clinical challenge is to decide the best time for nephron-sparing surgery (NSS) and if and when there may be value in intensifying or prolonging pre-operative chemotherapy. Thus far, response assessment is based purely on tumour shrinkage. However, it is recognised that the stromal subtype of WT, common in children with WT1 mutant tumours, may not shrink and may even show a paradoxical increase in tumour size owing to rhabdomyoblastic differentiation, even though it is a favourable histological subtype. Hence, having a technique that could monitor histological response during pre-operative chemotherapy would be useful in planning NSS. Advanced functional imaging using apparent diffusion coefficient (ADC) is a new approach that has the potential to make this distinction (Ref. 13). Furthermore, while WT needs to be surgically removed (Ref. 14), NRs may be left within a patient in some circumstances making their distinction from WTs essential for effective treatment. Patients with bilateral disease need to maintain maximal renal function to ensure longevity requiring advanced imaging and surgical techniques. Here, we review the most recent advances in these fields and explore the molecular biology aspects of bilateral WT.

#### Search strategy and selection criteria

References for this Review were identified through searches of PubMed, using appropriate search terms for each section, for the period from 1990 until August 2016 ('Nephroblastoma' or 'Wilms', 'Bilateral' and 'Nephroblastomatosis'). For the surgical section, only reviews by national or cooperative groups were included because of a recent comprehensive review of this aspect published in 2009 (Ref. 15). Only papers published in English were reviewed. The final reference list was generated on the basis of originality and relevance to the broad scope of this Review.

#### WT predisposition syndromes

Unlike adult carcinomas where cells have a lifetime to accumulate damage, the embryonic tumours of childhood are felt to represent random spontaneous genetic changes in a pool of cells that retain the pluripotent differentiation potential of their embryonic counterparts. However, in certain cases, a germline mutation predisposes to WT onset by either providing the first tumour suppressor gene 'hit', as previously discussed, or by causing sustained proliferation of renal precursors providing an optimal environment for a second transforming event. Not surprisingly, a much higher frequency of bilateral disease is observed in patients with predisposition syndromes.

Approximately 5% of WTs are associated with known constitutional predisposition syndromes; whilst over 100 syndromic associations are described (Ref. 1), the commoner ones fall into two major categories: those associated with genito-urinary malformation because of underlying abnormalities in the *WT1* gene (WT with Aniridia, Genitourinary abnormalities and mental Retardation (WAGR) syndrome; Denys–Drash syndrome (DDS)) and those associated with an overgrowth phenotype [Beckwith–Wiedemann syndrome (BWS) and Perlman syndrome].

WAGR syndrome is associated with 11p13 deletion encompassing the WT1 gene. The size of the deletion varies, with mental retardation observed in patients with large deletions. Subsequent to germline WT1 loss, the second somatic event leading to WT formation in patients with WAGR syndrome is commonly intragenic WT1 mutation, rather than a second 11p genomic loss, as the latter is likely to be cell lethal. Of children born with WAGR syndrome, 45-57% develop WT (Refs 16, 17). A range of germline intragenic WT1 mutations have been associated with DDS with the majority affecting the WT1 DNA-binding domain, specifically within exon 9 (Ref. 18). Although the penetrance of WT in children with constitutional WT1 mutation is likely much lower, around 74% children with the classical DDS triad develop WT, often with associated ILNRs (Ref. 18) (using the original narrow phenotypic definition of DDS and not including the more recently broadened phenotype with milder renal dysfunction/genitourinary abnormalities with WT1 mutation).

Germline aberration of WT1 is clearly associated with increase in bilateral disease as the overall rate of bilateral WT is 5% whereas patients with DDS show incidence of 20% (Ref. 18), and WAGR 17% (Ref. 19). A similarly high frequency (17.3%) of bilateral disease is observed in patients with BWS (Ref. 20), who show germline loss of imprinting (LOI) at 11p15, affecting IGF2 and H19 either by gain of DNA methylation or uniparental isodisomy giving two copies of the active paternal IGF2 allele. However, penetrance is much lower for BWS patients, as only 7.5% develop WT (Ref. 20), often associated with PLNRs. Perlman syndrome is similar to BWS in that both syndromes cause overgrowth, however, the greatest overall frequency of bilateral disease is observed in association with Perlman syndrome. Of the children who survive the prenatal period, 64% develop WT and 55% of

these are bilateral. Perlman syndrome is associated with *DIS3L2* mutation and frequently observed with nephroblastomatosis. Other germline genetic anomalies have been associated with bilateral WT, including duplication of 2p24.3 encompassing genes *DDX1* and *MYCN* (Ref. 21), *de novo* t(5;6)(q21;q21) affecting *HACE1* (Ref. 22) and mosaic variegated aneuploidy (Refs 23, 24).

None of these predisposing syndromes show 100% association with bilateral disease, as there is a requirement for a second event prior to tumour formation. The frequency of bilateral disease may be associated with the developmental timing at which the primary aberration occurs. For patients with Perlman syndrome, a very high number develop WT in one or both kidneys whereas for BWS this is much lower suggesting that, on a background of germline DIS3L2 mutation, a transforming second event occurs more readily, whereas on a background of IGF2 overexpression and H19 loss, there is less selection pressure for transformation. Another potential confounder is the presence of mosaicism in patients, where certain tissues may carry the aberration and others not, and even certain cells within the tissue, if the aberration occurs late in development.

#### Molecular features of bilateral WT (Fig. 1)

WT1 and bilateral WT. WT1 mutation is observed in  $\sim$ 12% sporadic WTs (Ref. 25) and germline WT1 mutation or loss significantly increases the likelihood of developing bilateral disease. In a comprehensive review of 117 published WT cases with germline WT1 alterations, the authors showed a frequency of bilateral WT in 24, 17 and 52% of the deletion, missense and truncation mutations groups (Ref. 26). When the truncation group was subdivided further, the frequency of bilateral WT was 50% for patients with frameshift and 54% for patients with nonsense mutations (Ref. 26). Two studies that performed WT1 analysis in large cohorts of nonsyndromic patients with WT found that 8/201 (4%) (Ref. 27) and 6/282 (2%) (Ref. 28) patients had constitutional WT1 mutation with three and two of these having bilateral disease, respectively. This shows that a relatively low frequency of cases thought to be sporadic may in fact be germline, despite the patients showing no other obvious clinical phenotype.

Taking the opposite approach, another study focused specifically on assessment of germline *WT1* status in patients with bilateral disease. By targeted sequencing of *WT1* in eight bilateral WTs (defined in this case as only synchronous bilateral tumours), three patients were found to have germline heterozygous nonsense mutations in *WT1* exon 8, leading to *WT1* protein truncation with no wild-type allele present in the tumours (Ref. 29). The other five patients had no *WT1* mutation and were not further characterised for germline or somatic mutation of other WT genes. A separate

study described a much higher frequency, with seven of eight patients with bilateral disease (defined here as either WT in each kidney or WT with NR in the other kidney) showing germline WT1 mutation (Ref. 30). The final patient had BWS and no WT1 mutation (Ref. 30). Of the seven WT1 germline mutant cases, three patients relapsed; all of whom initially had WT and one NR in the contralateral kidney. Two patients developed WT in the kidney with previous NR and one patient developed bilateral WTs. As one of these recurrences was 11 years later, the authors suggest careful follow up for patients with bilateral disease. Although no molecular analysis was performed on the recurrences, the authors did look for CTNNB1 mutation in the tumours and NRs. It has been hypothesised that WT1 mutation is an initiating event and CTNNB1 mutation a secondary event in WT tumourigenesis as WT1 mutations have been identified in both NRs and WTs, but CTNNB1 mutations only in the associated WTs (Ref. 31). However, the data shown in this study did not agree with this model, because for the three cases where both the WT and contralateral NR were examined for CTNNB1, two showed both the NR and WT were positive for CTNNB1 mutation while the last case was uninformative.

In a separate study where CTNNB1 mutations were specifically studied in a patient with germline WT1 mutation and bilateral WTs, both tumours had a second WT1 hit of loss of heterozygosity (LOH), while the right tumour had delta45S CTNNB1 mutation and the left side had S45P in all cell types and a T41A CTNNB1 mutation specific to a separately microdissected stromal component (Ref. 32). The surrounding kidney was shown to be absent for CTNNB1 mutation or LOH. These data support CTNNB1 mutation being a later event in WT tumourigenesis, which is further supported by the fact that new bilateral WTs subsequently developed with novel CTNNB1 mutations (S45C on the right; S45F on the left) (Ref. 32). A separate study that showed three of five tumours within one patient had different CTNNB1 mutations (delta45, S45C and S45P) (Ref. 33).

Although the evidence for CTNNB1 mutation being a late event is inconsistent, these studies, and others (Refs 34, 35) clearly demonstrate that WT1 mutation can follow the 2-hit tumour suppressor model for the development of cancer. However, the somatic genetics can be complex, with WT1 mutant proteins demonstrating tumour suppressor functions in some cases and oncogenic properties in others. The differing roles for WT1 are further supported by the difference in clinical phenotype observed in patients with WT1 loss and WT1 mutation; a dominant-negative effect is predicted for intragenic WT1 point mutations because of the more severe genitourinary phenotype observed in patients with DDS in comparison with with complete WT1 deletion (WAGR patients syndrome).

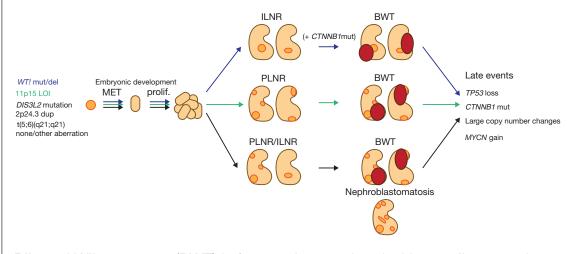

Bilateral Wilms tumour (BWT) is frequently associated with germline genetic or epigenetic aberrations.

Expert Reviews in Molecular Medicine © 2017 Cambridge University Press

#### FIGURE 1.

Bilateral Wilms tumour (BWT) is frequently associated with germline genetic or epigenetic aberrations. During kidney development, kidney precursor cells undergo mesenchymal to epithelial transition (MET) to form the epithelial structures of the normal kidney (light orange). In cases where cells carry germline aberrations (but not in every case), normal development is disrupted and retained embryonic tissue is found in the normal kidney (nephrogenic rests; dark orange). Intralobar nephrogenic rests (ILNR) are associated with WT1 mutation and perilobar nephrogenic rests (PLNR) are associated with 11p15 loss of imprinting (LOI). These lesions are considered precursors to Wilms tumour and are found in nearly all cases of bilateral Wilms tumour (BWT; dark red) although the molecular mechanisms involved in transformation are unknown. Mutation of CTNNB1 is likely to be a secondary event following germline WT1 mutation. Further late events are acquired over the progression of the tumour. Shown in black are several reported germline aberrations found in patients with BWT, however the genetic background is not always known and BWT could also arise from somatic mutation in each kidney.

IGF2 and bilateral WT. In healthy normal tissue, the expression of IGF2 (located at 11p15) is controlled by a nearby imprinting control centre, at which the DNA is methylated on the paternal allele and not methylated on the maternal allele. Expression of IGF2 occurs only when the imprinting control centre is methylated, i.e. from the paternal allele. This normal phenomenon, termed 'genomic imprinting' is disrupted in WTs. Somatic biallelic expression because of the loss of the silent maternal allele and duplication of the active paternal allele by LOH is observed in 32% and LOI by gain of methylation is observed in 37% WTs, with overall frequency of around 70% (Ref. 25), reviewed elsewhere (Ref. 36). The low frequency of tumours observed in patients with constitutional LOI may be explained by the presence of mosaicism. 11p15 aberration in lymphocyte DNA has been described in 12% of patients with bilateral WTs and 3% of unilateral sporadic WTs without reported syndromes or associated overgrowth (Ref. 2). Furthermore, mosaic LOI has been reported in the kidney in patients without constitutional aberration (Ref. 37). Therefore, the reverse may be true; that patients with 'germline' LOI may show LOI in many tissues, but not the kidney, hence the absence of tumour formation.

In addition to the strong association between constitutional LOI at 11p15 and an increased frequency of

bilateral WT, bilateral disease was also significantly more frequent in sporadic WTs with somatic LOI by gain of methylation, compared with tumours without (P < 0.001) (Ref. 25) and LOI by LOH was shown to occur infrequently in bilateral tumours compared with unilateral (Ref. 38). Therefore, despite a relatively low penetrance level, LOI by gain of methylation at 11p15 is clearly associated with both unilateral and bilateral WTs, indicating a disruption in normal epigenetic control.

Recently discovered WT genes. Besides WT1 and IGF2, several other genes or chromosomes have been analysed in bilateral WTs. Whether these are causative for the predisposition or for the individual tumour analysed remains unanswered and addressing the latter requires detailed analysis of multiple tissue samples from one individual, which is not always achieved in the small series or anecdotal series described. One study highlighted a specific case of bilateral WT in which isochromosome 7q was observed only in the left tumour (Ref. 39). Anaplastic histology, associated with TP53 mutation, is also frequently discordant between bilateral tumours and hence is believed to be a later event in tumourigenesis (Ref. 40). An example is the longitudinal analysis of a patient with bilateral disease, where TP53 mutation was not initially detected at diagnosis in biopsies of either side but was found 5

months later in the left kidney tumour (p173V > L), with a different mutation (p195I > T) being found at subsequent relapse 56 months later in the contralateral kidney, where a residual right-sided NR had transformed to WT (Ref. 41). A more recent study analysed MYCN and TP53 status in a pair of bilateral WTs and identified TP53 mutation and MYCN copy number gain in the left tumour with wild-type TP53 and activating MYCN mutation in the right tumour (Ref. 42). When the right kidney suffered a later recurrence, a different TP53 mutation and wild-type MYCN were found, suggesting this was a new tumour rather than relapse of the original. As the relapse was MYCN wild-type, gain of MYCN was clearly not required for tumour formation; however, it is interesting that both tumours contained activated MYCN, albeit by alternative mechanisms. These findings suggest that although MYCN gain and TP53 loss are late events in Wilms tumourigenesis, both molecular aberrations promote tumourigenesis.

Evidence from mouse models also highlights genetic events that may lead to bilateral disease including the combination of CTNNB1 mutation with KRAS activation in which mice developed bilateral WT-like renal epithelial tumours that were metastatic and multifocal (Ref. 43). However, KRAS has not been identified as a human WT-associated gene. On the other hand, Lin28a overexpression, led to mainly bilateral tumours (4/5 tumours observed in 50 mice) when it was serendipitously overexpressed from 'leaky' expression in a primordial germ cell lineage mouse model experiment (Ref. 44). A further mouse model inducing spatial and temporal control of Lin28a expression in mouse yielded 15 tumours in 15 mice; however, the frequency of bilateral lesions was not discussed. Lin28a human homologue LIN28B, was also shown to be overexpressed in the blastemal component of human WT (Ref. 44). LIN28 overexpression is associated with degradation of Let-7 miRNAs, and as Perlman syndrome is associated with DIS3L2 mutation, the nuclease that degrades poly-uridylated let-7 miRNAs (Ref. 45), and also shows high rates of bilateral WT, this indicates that the miRNA processing pathway may be particularly penetrant for generating bilateral WTs.

More recently, additional genes were found to be mutated in WT, including genes involved in early renal development (SIX1, SIX2 and SALL2) as well as genes involved in the miRNA processing pathway (DIS3L2, DGCR8, DICER1, DROSHA, XPO5 and TARBP2) (Refs 4, 5, 46, 47). It is currently unclear whether there is a link between these novel gene mutations and bilateral disease however mutations in several (DICER1, DROSHA, DGCR8, XPO5 and DIS3L2) have been observed in the germline (Refs 4, 5, 47, 48).

Finally, a very recent article showed intra tumour genetic heterogeneity in WT, bilateral WT appearing genetically distinct and probably arising independently one side from the other (Ref. 49). Such variable

heterogeneity will probably become predominant in the near future research to better understand the real genetic landscape of syndromic and nonsyndromic bilateral WT. It may have major implications in the clinical decision-making process to more accurately adapt and personalise treatment strategies for each individual cases.

# Molecular features of NRs and its clinical consequences

By contrast to WT, genetic and molecular studies of NR are scarce because of the difficulty of distinguishing NR from WT and specifically extracting suitable DNA from small microscopic lesions (Ref. 50). WT1 mutation was identified in the NR of 2/19 patients with WT (Ref. 51) and loss of 11p13 and 11p15 heterozygosity were found in the ILNR of 2/12 patients (Ref. 52). PLNRs also appeared to be associated with IGF2 overexpression and WT in 42 patients but these PLNRs displayed various genomic profiles suggesting that not all PLNR necessarily underwent malignant transformation (Ref. 53). Epigenetic research has recently shown intermediate levels of DNA methylation in NR compared with WT, these methylated regions becoming further methylated with the development of an associated WT (Refs 54, 56). To our knowledge, no molecular analysis of bilateral NRs has been reported so far. In the largest study of patients with diffuse nephroblastomatosis visible on imaging, no molecular analyses were described (Ref. 9).

Thus, differentiating WT from its associated and presumed precursor NR remains challenging on a molecular basis. It would be of great value clinically if imaging features could also contribute to the assessment of this distinction, to predict histological risk group and hence aid with surgical planning of NSS.

#### Clinical features

Despite the lack of controlled studies, reports from recently published cooperative, national groups or single institutional series from developing countries with at least 15 patients provide useful data allowing identification of some key features specific to bilateral WT (Refs 20, 56, 57, 58, 59, 60, 61, 62, 63, 64, 65). Clinical characteristics are detailed in Table 1. Age of onset of bilateral WT varied from 15 months to 3.6 years, the lowest being the Japanese series that also presented with the highest rate of associated anomalies, while the highest age of onset was observed in patients from Cape Town that had no associated anomalies (Refs 61, 62). We could argue that better screening of patients followed by paediatricians for other anomalies allows an earlier detection of an abdominal mass. A total of 120 (22%) patients among the 545 listed had associated syndromes or clinically relevant anomalies, the commonest being isolated genito-urinary anomalies (35%), i.e. hypospadias or undescended testis, that were not associated with an already described syndrome. The second most frequent anomaly was isolated

TABLE 1. CLINICAL FEATURES OF BILATERAL WT											
	AEIOP (Ref. 59)	SFCE (Ref. 64)	NWTS (Ref. 58)	JPLT (Ref. 62)	GPOH/SIOP9 (Ref. 65)	UKW2 (Ref. 60)	Netherlands (Ref. 56)	Egypt (Ref. 63)	Durban (Ref. 57)	Cape Town (Ref. 61)	Total
Number of	93	49	188	31	28	70	25	22	20	19	545
patients Date of study Median or mean age	1990–2011 24 m [5–86]	1993–2001 2.3 y [1.7 m- 8.4y]	1986–1994 32 m [1–127]	1996–2011 15 m [7–62]	1989–1994 1.9 y	1980–1995 24.4 m [1–102]	1967–2007 1.03 y [0.27–5.35]	1993–2008 3y [1–9]	2002–2012 2.5y [10 m-9y]	1981–2003 3.6 y [0.6–7.9]	1967–2012
Sex	32 M 61 F	18 M 31 F	74 M 114 F	16 M 15 F		28 M 42 F	7 M 18 F	10 M 12 F	11 M 9 F	7 M 12 F	203 M 314 F
BWS DD	1	4	10 0	0 2 with WT1 mutation		2 3	2 3		0	0 0	17 14
WAGR Isolated aniridia	2 2	3	1 6	0	At least one with 11p13 deletion	5 0	0		0	0	11 7
Isolated HH	5	1	15	0		0	0		1	0	22
Perlman GU anomalies	1 0	1	0 6 hypospadias 11 undescended testis	0 3 hypospadias 4 undescended testis 1 horseshoe kidney		2 15	0		1 hypospadias with undescended testis	0	4 42
Other	1 Prune Belly 1 Mental and growth retardation	0	0	1 familial WT		0	0		0	0	3
WT1 mutation	grown retaldation			21 (68%)							21
S or Me	All S	All S	All S	All S	All S	All S	14 S 11 Me	19 S 3 Me		14 S 5 Me	506 S 19 Me
Metastatic	11 (12%)	5 (10%)	16 (8.5%)	2 (6%)	3 (11%)	9 (13%)	2 (8%)	0	4 (20%)	1 (5%)	53 (9.7%)

M, male; F, female; m, months; y, years; BWS, Beckwith—Wiedemann Syndrome; DD, Denis-Drash; WAGR, Wilms, Aniridia, Genito-urinary malformations and mental Retardation; HH, hemi-hypertrophy; GU, genito-urinary; S, synchronous; Me, metachronous.

hemi-hypertrophy observed in 22 (18.3%) patients. The three syndromes associated with different 11p abnormalities (WAGR, DDS and BWS) were equally represented, ranging from 2 to 3% of the whole cohort and from 9.1 to 14.1% of the patients with clinical anomalies. Conversely, bilateral WT has been reported in 17.3% of BWS patients (Ref. 20), which was three times higher than in the whole WT population, but similar to the rate reported in DDS and WAGR (Refs 18, 19, 20). Hemihypertrophy and nephromegaly have been reported as major risk factors of developing a WT, nephromegaly being particularly linked with bilateral cases (Ref. 66). Molecular features of an unselected series of bilateral WT have only been reported by the Japanese national WT group, who found a high proportion (68%) with WT1 mutation (Ref. 62). It should be noted however that the Japanese population has a much lower proportion of WT associated LOI at 11p15 than is found in populations of largely Caucasian descent (Ref. 67). No further data on the clinical, radiological, pathological and treatment differences between patients with or without syndromic patterns were displayed in these national series.

The only national series reporting on bilateral disease associated with nephroblastomatosis presented 52 patients with hyperplastic perilobar nephroblastomatosis, including three patients with unilateral lesions and 49 with bilateral lesions. Among them, 24 developed a WT in their follow-up; 13 a single WT and 11 developed two or more synchronous or metachronous uni or bilateral WTs. The histology of the nephrectomy showed a higher percentage of anaplastic WT (33% of those who developed a WT, 15% of the whole cohort) (Ref. 9). Distinguishing nephroblastomatosis from WT at diagnosis is one of the most difficult aspects of bilateral disease and has clinical significance as the overall prognosis of having a WT associated with nephroblastomatosis led to worse overall and event free survival compared to having an isolated WT (Ref. 68). The study of multiple nephroblastomatosis cases described here showed that the initial biopsy did not aid with distinction in 63% of cases (Ref. 9). Instead, the most reliable pathologic feature seemed to be the presence of a well-defined fibrous pseudo-capsule separating the lesion from the adjacent normal kidney in WT (Ref. 9).

### Radiological features

Bilateral WTs are usually associated with NRs that are small, microscopic lesions not visible on imaging. However, some cases present with one or more expansile lesions seen on imaging. The smallest lesion detectable by ultrasound is at least 8 and 5 mm by CT scan or MRI (Ref. 69). Distinguishing NR from WT is difficult, the most characteristic feature of NR at diagnosis being their diffuse homogeneity both before and after contrast agent administration. After chemotherapy, MRI has been shown to differentiate the active NR and WT (bright on T2 and STIR

sequences) from inactive NR and treated WT (dark on T2-weighted images and STIR sequences). The shape of the lesion may aid distinction because of the more oblong or lenticular shape of NRs; however, they can also be spherical like WT, resulting in less than perfect specificity and sensitivity of MRI and CT in the distinction between WT, NR and nephroblastomatosis (Ref. 70).

Nephroblastomatosis in its diffuse hyperplastic perilobar form is confined to the periphery of the kidneys. Its appearance is usually hypointense to the cortex and isointense to the medulla in MRI nonenhanced T1-weighted images, and hyperintense on T2-weighted images with similar appearance of the cortex. Contrast enhanced MRI or CT make the lesions the most conspicuous (Fig. 2) (Ref. 9).

The recent development of diffusion-weighted MRI in paediatric abdominal tumours (Ref. 71) has shown an inverse relationship between the cellularity of extra cranial tumours and the ADC of these tumours (Ref. 72). The use of ADC measurements to enable differentiation between benign and malignant tumours shows controversial results, potentially explained by a difference in the drawing of the region of interest that should not include any necrotic or cystic area as these areas render ineffective ADC measurement (Refs 71, 72). So far, in WTs, diffusion-weighted MRI has been able to stratify WT histological subtypes with significantly lower values observed in high-risk blastemaltype WTs compared with intermediate risk stromal, regressive and mixed-type. No significant difference in ADC was found between blastemal-type WTs and intermediate risk epithelial-type (Ref. 13). This may be particularly important for identifying the proportion of blastema that has responded to chemotherapy, and the proportion of residual chemotherapy-resistant blastema, as mentioned in the introduction. Ongoing studies are assessing the prognostic significance of these measurements.

#### Treatment for bilateral disease

The preoperative chemotherapy regimen favoured when primary surgery was not performed was a course of Vincristine and Actinomycin D, with or without Doxorubicin for a mean duration of about 3 months before the first surgery (Table 2). The timing of performing Nephron NSS or radical nephrectomy reached a consensus on the need to operate before the 12th week of preoperative chemotherapy, because of the risk of anaplastic transformation (Ref. 73), then because continuing chemotherapy longer will not facilitate conservative resection (Ref. 65) and because nonresponding tumours on radiological assessment may be differentiated tumours (like stromal type) that will not shrink more under further chemotherapy. NSS was performed in 344/517 (66%) patients, combining radical nephrectomy on one side and NSS on the other side (n = 192), bilateral NSS (n = 127), unilateral NSS and

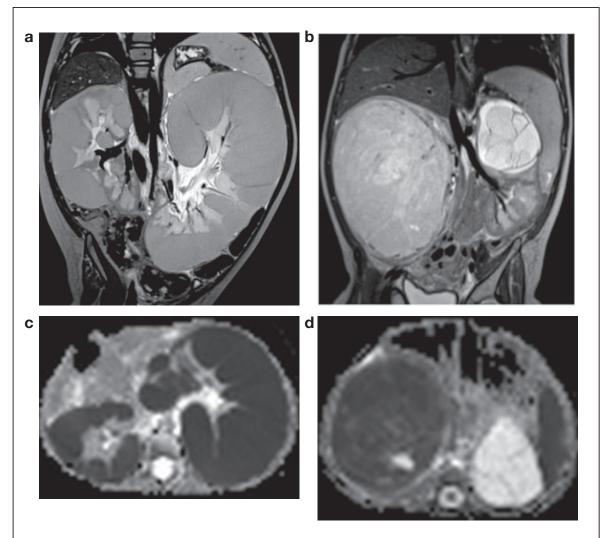

MRI images of bilateral nephroblastomatosis enhancing the diffuse homogeneity and the rind-like peripheral location of the lesions a compared to the heterogeneity and round shape of bilateral WT b.

Expert Reviews in Molecular Medicine © 2017 Cambridge University Press

#### FIGURE 2.

MRI images of bilateral nephroblastomatosis enhancing the diffuse homogeneity and the rind-like peripheral location of the lesions (a) compared with the heterogeneity and round shape of bilateral WT (b). The left kidney seems suitable to a nephron sparing surgery as the mass arises from the superior pole above the left pedicle (b). Corresponding apparent diffusion coefficient (ADC) maps demonstrate low ADC in both kidneys with nephroblastomatosis (c) but different ADC values between the right solid nephroblastoma and the left cystic tumour (d).

biopsy on the other side (n = 11) or unilateral NSS alone (n = 14) (Table 3). Twenty-two additional NSS were performed by the Durban surgical team but with no detail on the side of the surgery (Ref. 57). For central tumours involving the renal hilus, a longitudinal partial nephrectomy was reported in five bilateral WT patients, three of them carrying a *WT1* mutation, with good oncological and outcome results (Ref. 74).

The quality of resection could be evaluated by the number of surgical complications and the number of stage III. Surgical complications occurred in 40/517 (7.7%) patients leading to death in two Italian patients

(one chylous ascites and one acute cerebral ischaemia) (Ref. 59) (Table 3). These surgical fatal complications led the Italian group to advocate for a more centralised management of bilateral WT, also noticing that the highest rate of conservative procedures arose from a single expert institution (Ref. 59).

The final pathological analysis showed about 30% WTs were stage III in major series (Refs 58, 59, 64, 65) but without distinguishing radical nephrectomy from NSS. Reasons for stage III were not detailed, but one could argue positive margins as well as omission of lymph nodes sampling that seems more

TABLE 2.  TREATMENT MODALITIES AND OUTCOME OF BILATERAL WT PATIENTS											
	AEIOP (Ref. 59)	SFCE (Ref. 64)	NWTS (Ref. 58)	JPLT (Ref. 62)	GPOH/ SIOP9 (Ref. 65)	UKW2 (Ref. 60)	Netherlands (Ref. 56)	Egypt (Ref. 63)	Durban (Ref. 57)	Cape Town (Ref. 61)	
Number of patients/kidneys	93/176	49/94	188/376	31/56	28/	70/114	25/	22/	20/37	19/	
Preop CT  Duration preop CT  Histology	43 VA 37 VAD 1 +Ifo + Carbo 6 primary surgery 12 weeks (1–40)	VA 10 1st line 6 2nd line (add D or E+C) 4 3rd line 80 days (47–89)	83 primary surgery	11 EE4A 13 DD4A 9 modif (upgrade EE to DD, add C + Carbo) 7 primary surgery 14.2 weeks (8–24)	28 VA	13 primary surgery	SIOP protocols since 1971	6 primary surgery 10 VA 6 VAD	10 VA 4 VAD 5 VA*3 1 VA + E + Ifo + cisplat	3 VA 11 VAD 1 VADC 4 VADCE	
Stage 1 Stage 2 Stage 3 No stage Low risk Intermediate risk High risk (Blastema only)	25 (27%) 26 (28%) 28 (30%) 14 (15%) With IR 67 (76%) 8 (9%)	19 (40%) 14 (30%) 14 (30%) 2 16 (15%) 78 (83%) 0	63 (17%) 215 (57%) 73 (19%) 12 (7%) ? 78 (29%) 17 (7%)		15 (54%) 2 (7%) 11 (39%) 1 27	7 (10%)		11 (50%) 11 (50%) 0 0 With IR 17 (77%) 5 (23%)	6? 9 (47%)	6 (32%) 12 (63%) 1 (5%) 0 1 (5%) 8 (42%) 8 (42%)	
Diffuse Anaplasia NR	10 (12%)	2 (2%) 37 Kidneys (39%)	16 (6%) 17 Kidneys	0	0	With above 21 (30%)		With above	With above	2 (11%) 18 (95%)	
Postop CT		4 no postop CT (no response to preop CT) 18 VA 22 VAD 4 VA + other drugs	(5.5%) EE4A DD4A 2 <sup>nd</sup> line in 87 (46%)		Stage 2 regimen	59 VAD 5 VA + C 5 VA 1 V		10 VA 7 VAD 4 VAD + Ifo + Eto 1 died at preop phase			
Radiotherapy Relapse OS/EFS	20 (22%) 27 (29%) 80%/66.5% (4y)	11 (22%) 7 (14%) 89%/83% (5y)	64 (34%) 54 (28%) 84%/70% (8y)	4 (13%) (13%) 93%/85% (5y)	(18%) 85%/80%	21 (30%) 16 (23%) 69% (6y)	5 (20%) 75.6% (20y)	0 1 (4.5%) 61% (3y)	13 (65%) 2 (10%) 85% (2y)	2 (11%) 6 (32%) 51.6%/29.2% (5y) for S 80%/80% (5y) for Me	
ESRD	At least 1 (1%)	7 (14%)	23 (12%)	4 (13%)		5 (7%)	8 (32%)	1 (5%)	2 (10%)	2 (11%)	

CT, chemotherapy; V, vincristine; A, Actinomycin D; D, doxorubicin; C, cyclophosphamide; E, etoposide; Ifo, ifosfamide; carbo, carboplatin; cisplat, cisplatine; ESRD, end-stage renal disease; NR, nephrogenic rests; S, synchronous; Me, metachronous.

RN, radical nephrectomy; NSS, nephron sparing surgery; GI, gastro-intestinal; NA, not assessed.

frequent in bilateral WT operated on by NSS (Ref. 75). Despite this high rate of stage III, and the fact that not all stage III patients received radiotherapy, administered at the discretion of the local physician (Refs 59, 64), the event-free and overall survival ranged from 61%/66.5% to 93%/85%, respectively (Table 2). In a single retrospective review of bilateral WT cases, the local recurrence rates after NSS did not prove to be linked to the margin status despite the small number of cases (Ref. 76). However, all patients with positive margins were irradiated. The case for radiotherapy in stage III patients is still a matter of debate as in the French and Italian series, 35 and 43% of stage III patients respectively did not receive radiotherapy and were all alive at last follow-up (Ref. 64).

Unfavourable histology (blastemal type and diffuse anaplasia) ranged from 2% (Ref. 64) to 53% (Ref. 61) (median 21%) and correlated with outcome (Table 2). Like for unilateral WT, histology remains a major risk factor for outcome of bilateral WT, even with adapted postoperative chemotherapy. A real difference in overall survival was also noticed between synchronous and metachronous disease however only one study separated the samples and sample size was small (Table 2) (Ref. 61). Among the studies involving only synchronous disease, the relapse rate ranged from 13 to 29% (Table 2), with around half being only local relapse of whom half were treated by repeat NSS (Refs 58, 77). No details were given on the survival or recurrence rate depending on the presence or absence of associated anomalies or syndromes whether the bilateral disease was synchronous or metachronous.

#### End Stage Renal Disease (ESRD) after bilateral WT

The major concern for bilateral WT patients after complete remission of the disease is the evolution of their renal function at long-term follow-up. ESRD was estimated at 0.6% of unilateral nonsyndromic WT but increased to 6.7% for patients with genito-urinary anomalies, 36% for patients with WAGR and 74% for DDS patients (Ref. 78). In cases of bilateral WT, ESRD was 11.5% at a mean of 11.5 years follow-up for nonsyndromic patients, 25% for patients with genito-urinary anomalies, 90% for patients with WAGR and 50% for DDS patients (Ref. 78). Hypertension is another concerning risk at long-term follow-up and has been estimated in a recent analysis of GPOH patients at 66.7% of patients undergoing total nephrectomy on one side versus 20% for patients undergoing bilateral NSS. In a recent single institution review of their bilateral WT operated on by NSS in 92.9% of cases, the authors showed a treated hypertension rate of 30.6% of the 36 living patients at a median follow-up of 3.7 years (Ref. 79). An additional seven patients presented nontreated persistent systolic or diastolic blood pressure readings between the 90th and 95th percentile for their age group increasing the rate of hypertension in the cohort to 50%. The renal

function assessed by Schwartz formula showed 36.1% of patients having an estimated glomerular filtration rate of less than 90 ml/min/1.73 m<sup>2</sup> but none had <60 (Ref. 80).

#### **Conclusions**

Advances in understanding the molecular basis of WT hold much promise for improving the management of the rare but challenging scenario of bilateral disease. Surgical treatment strives to preserve renal function through NSS without compromising complete tumour excision. This is generally facilitated by pre-operative chemotherapy, which brings additional information from assessment of histological response.

Interpretation of the completeness of tumour excision may be confounded by the difficulties in distinguishing NR from fully malignant WT. Here, epigenetic changes may add to current knowledge about the key genetic drivers (WT1 and IGF2 disruption) early in renal development and those occurring as later events (MYCN, TP53 and CTNNB1 mutation). Recent research has highlighted new pathways associated with WT formation, including mutation of new genes involved in renal development and the miRNA processing pathway. The contribution of mutation in these genes to bilateral disease and, separately, to risk of renal failure, requires further assessment by epidemiological studies in combination with molecular analysis. It is likely that these questions will be answered in a relatively short time scale because of large-scale collaborations and ever decreasing costs of molecular analysis.

There remains a need for noninterventional methods to predict histological subtype so that decisions about intensification of pre-operative chemotherapy and timing of surgery can be planned to maximise the possibility of NSS. Recent advances in MRI diffusion measurements and in detecting circulating tumour DNA may aid in assessment here (Ref. 55). Understanding the full genetic spectrum of bilateral WT is important for treatment planning and follow up to optimise the overall survival of these children, many of whom are expected to have constitutional mutations in WT predisposition genes. These may contribute to their risk of further tumours and of end stage renal failure as well as increased tumour risk in their offspring. Optimum management of bilateral WT requires an experienced multi-disciplinary team with input from the point of diagnosis of all the above specialist areas to achieve the best outcome for each patient.

#### **Acknowledgements**

JC's contribution to this article was funded by EU-FP7 P-medicine project: From data sharing and integration via VPH models to personalised medicine (Grant number 270089) and SI's contribution by EU-FP7 project European Network for Cancer research in Children and Adolescents (ENCCA, grant number 261474). The Pritchard-Jones laboratory is additionally funded by

Cancer Research UK (C1188/A4614), Great Ormond Street Hospital Children's Charity and Children with Cancer. KPJ is part supported by the NIHR GOSH UCL Biomedical Research Centre. CB's contribution is funded by the Association Léon Bérard Enfant Cancéreux (ALBEC) charity.

#### References

- Scott R.H. et al. (2006) Syndromes and constitutional chromosomal abnormalities associated with Wilms tumour. *Journal of Medical Genetics* 43(9), 705-715
- Scott R.H. et al. (2008) Constitutional 11p15 abnormalities, including heritable imprinting center mutations, cause nonsyndromic Wilms tumor. Nature Genetics 40(11), 1329-1334
- Hanks S. et al. (2014) Germline mutations in the PAF1 complex gene CTR9 predispose to Wilms tumour. Nature Communications 5, 4398
- Walz A.L. et al. (2015) Recurrent DGCR8, DROSHA, and SIX Homeodomain Mutations in Favorable Histology Wilms Tumors. Cancer Cell 27(2), 286-297
- Wegert J. et al. (2015) Mutations in the SIX1/2 pathway and the DROSHA/DGCR8 miRNA microprocessor complex underlie high-risk Blastemal type Wilms Tumors. Cancer Cell 27(2), 298-311
- Beckwith J.B., Kiviat N.B. and Bonadio J.F. (1990) Nephrogenic rests, Nephroblastomatosis, and the Pathogenesis of Wilms' Tumor. Fetal & Pediatric Pathology 10(1-2), 1-36
- 7. Beckwith J.B. (1998) Nephrogenic rests and the pathogenesis of Wilms tumor: developmental and clinical considerations. *Am J Med Genet* **79**(4), 268-273
- Hennigar R.A., O'Shea P.A. and Grattan-Smith J.D. (2001) Clinicopathologic features of nephrogenic rests and nephroblastomatosis. Advances in Anatomic Pathology 8(5), 276-289
- Perlman E.J. et al. (2006) Hyperplastic perilobar nephroblastomatosis: long-term survival of 52 patients. Pediatric Blood & Cancer 46(2), 203-221
- Breslow N. et al. (1993) Epidemiology of Wilms tumor. Med Pediatr Oncol 21(3), 172-181
- Ritchey M.L. et al. (2005) Fate of bilateral renal lesions missed on preoperative imaging: a report from the National Wilms Tumor Study Group. The Journal of Urology 174(4 Pt 2), 1519-1521; discussion 21
- Stiller C.A. and Olshan A. (2014) Epidemiology of renal tumours of childhood. In *Renal Tumours of Childhood* (Pritchard-Jones K. and Dome J. eds), pp. 1-17. Springer-Verlag, Berlin, Heidelberg
- Hales P. et al. (2015) A multi-Gaussian model for apparent diffusion coefficient histogram analysis of Wilms' tumour subtype and response to chemotherapy. NMR in Biomedicine 28(8), 948-957
- Godzinski J., Graf N. and Audry G. (2014) Current concepts in surgery for Wilms tumor--the risk and function-adapted strategy. European Journal of Pediatric Surgery: Official Journal of Austrian Association of Pediatric Surgery = Zeitschrift fur Kinderchirurgie 24(6), 457-460
- Ehrlich P.F. (2009) Bilateral Wilms' tumor: the need to improve outcomes. Expert Review of Anticancer Therapy 9(7), 963-973
- Muto R. et al. (2002) Prediction by FISH analysis of the occurrence of Wilms tumor in aniridia patients. American Journal of Medical Genetics 108(4), 285-289
- Fischbach B.V. et al. (2005) WAGR syndrome: a clinical review of 54 cases. Pediatrics 116(4), 984-988
- Mueller R.F. (1994) The Denys-Drash syndrome. *Journal of Medical Genetics* 31(6), 471-477
- Breslow N.E. et al. (2003) Characteristics and outcomes of children with the Wilms tumor-Aniridia syndrome: a report from the National Wilms Tumor Study Group. Journal of Clinical Oncology: Official Journal of the American Society of Clinical Oncology 21(24), 4579-4585
- Porteus M.H. et al. (2000) Characteristics and outcome of children with Beckwith–Wiedemann syndrome and Wilms' tumor: a report from the National Wilms Tumor Study Group. Journal of Clinical Oncology: Official Journal of the American Society of Clinical Oncology 18(10), 2026-2031

 Fievet A. et al. (2013) Involvement of germline DDX1-MYCN duplication in inherited nephroblastoma. European Journal of Medical Genetics 56(12), 643-647

- 22. Slade I. *et al.* (2010) Constitutional translocation breakpoint mapping by genome-wide paired-end sequencing identifies HACE1 as a putative Wilms tumour susceptibility gene. *Journal of Medical Genetics* **47**(5), 342-347
- 23. Kawame H. et al. (1999) Syndrome of microcephaly, Dandy-Walker malformation, and Wilms tumor caused by mosaic variegated aneuploidy with premature centromere division (PCD): report of a new case and review of the literature. Journal of Human Genetics 44(4), 219-224
- Kajii T. et al. (2001) Cancer-prone syndrome of mosaic variegated aneuploidy and total premature chromatid separation: report of five infants. American Journal of Medical Genetics 104(1), 57-64
- Scott R.H. et al. (2012) Stratification of Wilms tumor by genetic and epigenetic analysis. Oncotarget 3(3), 327-335
- Royer-Pokora B. et al. (2004) Twenty-four new cases of WT1 germline mutations and review of the literature: genotype/phenotype correlations for Wilms tumor development.
   American Journal of Medical Genetics Part A 127A(3), 249-257
- Diller L. et al. (1998) Constitutional WT1 mutations in Wilms' tumor patients. Journal of Clinical Oncology: Official Journal of the American Society of Clinical Oncology 16(11), 3634-3640
- Little S.E. et al. (2004) Frequency and heritability of WT1 mutations in nonsyndromic Wilms' tumor patients: a UK Children's Cancer Study Group Study. Journal of Clinical Oncology: Official Journal of the American Society of Clinical Oncology 22(20), 4140-4146
- 29. Hu M. *et al.* (2013) Bilateral Wilms tumor and early presentation in pediatric patients is associated with the truncation of the Wilms tumor 1 protein. *The Journal of Pediatrics* **163**(1), 224-229
- 30. Royer-Pokora B. et al. (2008) Clinical relevance of mutations in the Wilms tumor suppressor 1 gene WT1 and the cadherin-associated protein beta1 gene CTNNB1 for patients with Wilms tumors: results of long-term surveillance of 71 patients from International Society of Pediatric Oncology Study 9/Society for Pediatric Oncology. Cancer 113(5), 1080-1089
- 31. Fukuzawa R. *et al.* (2007) Sequential WT1 and CTNNB1 mutations and alterations of β-catenin localisation in intralobar nephrogenic rests and associated Wilms tumours: two case studies. *Journal of Clinical Pathology* **60**(9), 1013-1016
- 32. Uschkereit C. et al. (2007) Different CTNNB1 mutations as molecular genetic proof for the independent origin of four Wilms tumours in a patient with a novel germ line WT1 mutation. Journal of Medical Genetics 44(6), 393-396
- 33. Kusafuka T. *et al.* (2002) Codon 45 of the beta-catenin gene, a specific mutational target site of Wilms' tumor. *International Journal of Molecular Medicine* **10**(4), 395-399
- Ladanyi M. and Gerald W. (1994) Fusion of the EWS and WT1 genes in the desmoplastic small round cell tumor. *Cancer Research* 54(11), 2837-2840
- 35. Ito E. et al. (2003) A tetraspanin-family protein, T-cell acute lymphoblastic leukemia-associated antigen 1, is induced by the Ewing's sarcoma-Wilms' tumor 1 fusion protein of desmoplastic small round-cell tumor. The American Journal of Pathology 163(6), 2165-2172
- 36. Maschietto M. *et al.* (2014) The IGF signalling pathway in Wilms tumours—a report from the ENCCA Renal Tumours Biology-driven drug development workshop. *Oncotarget* 5(18), 8014-8026
- 37. Ohlsson R. *et al.* (1999) Mosaic allelic insulin-like growth factor 2 expression patterns reveal a link between Wilms' tumorigenesis and epigenetic heterogeneity. *Cancer Research* **59**(16), 3889-3892
- 38. Little M.H. *et al.* (1992) Allelic loss on chromosome 11p is a less frequent event in bilateral than in unilateral Wilms' tumours. *European Journal of Cancer* **28A**(11), 1876-1880
- 39. Sandoval C. et al. (1998) Isochromosome 7q and Wilms tumor. Cancer Genetics and Cytogenetics 104(1), 61-65
- Hamilton T.E. et al. (2006) Bilateral Wilms' tumor with anaplasia: lessons from the National Wilms' Tumor Study. Journal of Pediatric Surgery 41(10), 1641-1644

- Popov S.D. et al. (2013) Bilateral wilms tumor with TP53related anaplasia. Pediatric and Developmental Pathology: The Official Journal of the Society for Pediatric Pathology and the Paediatric Pathology Society 16(3), 217-223
- Williams R.D. et al. (2015) Multiple mechanisms of MYCN dysregulation in Wilms tumour. Oncotarget 6(9), 7232-7243
- Clark P.E. et al. (2011) beta-Catenin and K-RAS synergize to form primitive renal epithelial tumors with features of epithelial Wilms' tumors. The American Journal of Pathology 179(6), 3045-3055
- Urbach A. et al. (2014) Lin28 sustains early renal progenitors and induces Wilms tumor. Genes & Development 28(9), 971-982
- Chang H.M. et al. (2013) A role for the Perlman syndrome exonuclease Dis3l2 in the Lin28-let-7 pathway. Nature 497(7448), 244-248
- Torrezan G.T. et al. (2014) Recurrent somatic mutation in DROSHA induces microRNA profile changes in Wilms tumour. Nature Communications 5, 4039
- Rakheja D. et al. (2014) Somatic mutations in DROSHA and DICER1 impair microRNA biogenesis through distinct mechanisms in Wilms tumours. Nature Communications 2, 4802
- 48. Wu M.K. *et al.* (2013) Biallelic DICER1 mutations occur in Wilms tumours. *The Journal of Pathology* **230**(2), 154-164
- Cresswell G.D. et al. (2016) Intra-Tumor genetic heterogeneity in Wilms Tumor: clonal evolution and clinical implications. EBioMedicine 9, 120-129
- Perlman E., Dijoud F. and Boccon-Gibod L. (2004)
   [Nephrogenic rests and nephroblastomatosis]. Annales de pathologie 24(6), 510-515
- 51. Park S. et al. (1993) Inactivation of WT1 in nephrogenic rests, genetic precursors to Wilms' tumour. Nat Genet 5(4), 363-367
- Charles A.K., Brown K.W. and Berry P.J. (1998) Microdissecting the genetic events in nephrogenic rests and Wilms' tumor development. *American Journal of Pathology* 153(3), 991-1000
- Vuononvirta R. et al. (2008) Perilobar nephrogenic rests are nonobligate molecular genetic precursor lesions of insulinlike growth factor-II-associated Wilms tumors. Clinical Cancer Research 14(23), 7635-7644
- Charlton J. et al. (2015) Comparative methylome analysis identifies new tumour subtypes and biomarkers for transformation of nephrogenic rests into Wilms tumour. Genome Medicine 7, 11
- Charlton J. et al. (2014) Methylome analysis identifies a Wilms tumor epigenetic biomarker detectable in blood. Genome Biology 15(8), 434
- Aronson D.C. et al. (2011) Long-term outcome of bilateral Wilms tumors (BWT). Pediatric Blood & Cancer 56(7), 1110-1113
- Hadley G.P., Mars M. and Ramdial P.K. (2013) Bilateral Wilms' tumour in a developing country: a descriptive study. Pediatric Surgery International 29(5), 419-423
- Hamilton T.E. et al. (2011) The management of synchronous bilateral Wilms tumor: a report from the National Wilms Tumor Study Group. Annals of Surgery 253(5), 1004-1010
- Indolfi P. et al. (2013) Synchronous bilateral Wilms tumor: a report from the Associazione Italiana Ematologia Oncologia Pediatrica (AIEOP). Cancer 119(8), 1586-1592
- Kumar R., Fitzgerald R. and Breatnach F. (1998) Conservative surgical management of bilateral Wilms tumor: results of the United Kingdom Children's Cancer Study Group. *The Journal of Urology* 160(4), 1450-1453
- Millar A.J. et al. (2005) Bilateral Wilms' tumors: a singlecenter experience with 19 cases. Journal of Pediatric Surgery 40(8), 1289-1294
- Oue T. et al. (2014) Bilateral Wilms tumors treated according to the Japan Wilms Tumor Study Group protocol. Pediatric Blood & Cancer 61(7), 1184-1189

63. Sarhan O.M. *et al.* (2010) Bilateral Wilms' tumors: single-center experience with 22 cases and literature review. *Urology* **76**(4), 946-951

- Sudour H. et al. (2012) Bilateral Wilms tumors (WT) treated with the SIOP 93 protocol in France: epidemiological survey and patient outcome. Pediatric Blood & Cancer 59(1), 57-61
- 65. Weirich A. et al. (2004) Survival in nephroblastoma treated according to the trial and study SIOP-9/GPOH with respect to relapse and morbidity. Annals of Oncology: Official Journal of the European Society for Medical Oncology / ESMO 15(5), 808-820
- DeBaun M.R., Siegel M.J. and Choyke P.L. (1998) Nephromegaly in infancy and early childhood: a risk factor for Wilms tumor in Beckwith–Wiedemann syndrome. *The Journal of Pediatrics* 132(3 Pt 1), 401-404
- 67. Fukuzawa R. *et al.* (2004) Epigenetic differences between Wilms' tumours in white and east-Asian children. *Lancet* **363**(9407), 446-451
- 363(9407), 446-451
  68. Bergeron C. et al. (2001) Does nephroblastomatosis influence the natural history and relapse rate in Wilms' tumour? A single centre experience over 11 years. European Journal of Cancer 37(3), 385-391
- Rohrschneider W.K. et al. (1998) US, CT and MR imaging characteristics of nephroblastomatosis. Pediatric Radiology 28(6), 435-443
- Gylys-Morin V. et al. (1993) Wilms tumor and nephroblastomatosis: imaging characteristics at gadolinium-enhanced MR imaging. Radiology 188(2), 517-521
- 71. Kocaoglu M. *et al.* (2010) Pediatric abdominal masses: diagnostic accuracy of diffusion weighted MRI. *Magnetic Resonance Imaging* **28**(5), 629-636
- Humphries P.D. et al. (2007) Tumors in pediatric patients at diffusion-weighted MR imaging: apparent diffusion coefficient and tumor cellularity. Radiology 245(3), 848-854
- 73. Shamberger R.C. *et al.* (2006) Bilateral Wilms' tumors with progressive or nonresponsive disease. *Journal of Pediatric Surgery* **41**(4), 652-657
- Fuchs J. et al. (2011) Nephron sparing surgery for synchronous bilateral nephroblastoma involving the renal hilus. The Journal of Urology 186(4), 1430-1436
- Wang H.H. et al. (2014) Use of nephron sparing surgery and impact on survival in children with Wilms tumor: a SEER analysis. The Journal of Urology 192(4), 1196-1202
- Kieran K. et al. (2013) Margin status and tumor recurrence after nephron-sparing surgery for bilateral Wilms tumor. *Journal of Pediatric Surgery* 48(7), 1481-1485
- Kieran K. et al. (2014) Repeat nephron-sparing surgery for children with bilateral Wilms tumor. Journal of Pediatric Surgery 49(1), 149-153
- Breslow N.E. et al. (2005) End stage renal disease in patients with Wilms tumor: results from the National Wilms Tumor Study Group and the United States Renal Data System. The Journal of Urology 174(5), 1972-1975
- Hubertus J. et al. (2015) Development of hypertension is less frequent after bilateral nephron sparing surgery for bilateral Wilms tumor in a long-term survey. The Journal of Urology 193(1), 262-266
- Davidoff A.M. et al. (2015) Overall survival and renal function of patients with synchronous bilateral Wilms Tumor undergoing surgery at a single institution. Annals of Surgery 262(4), 570-576

\*Corresponding author:

Prof. K. Pritchard-Jones,

Cancer Section, Developmental Biology & Cancer Programme, UCL Institute of Child Health,

University College London,

30 Guilford Street,

London WC1N 1EH, UK.

E-mail: k.pritchard-jones@ucl.ac.uk